

FIG. 1

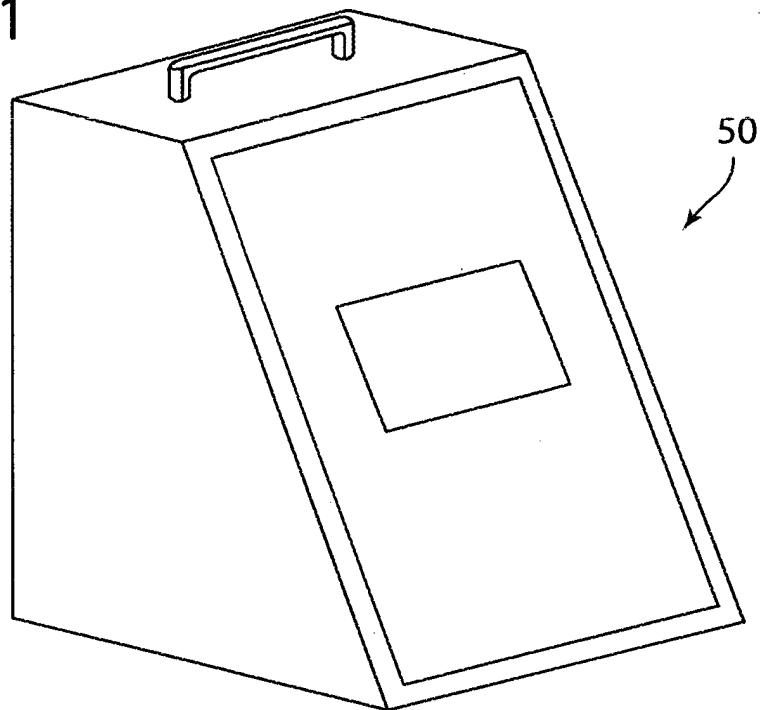

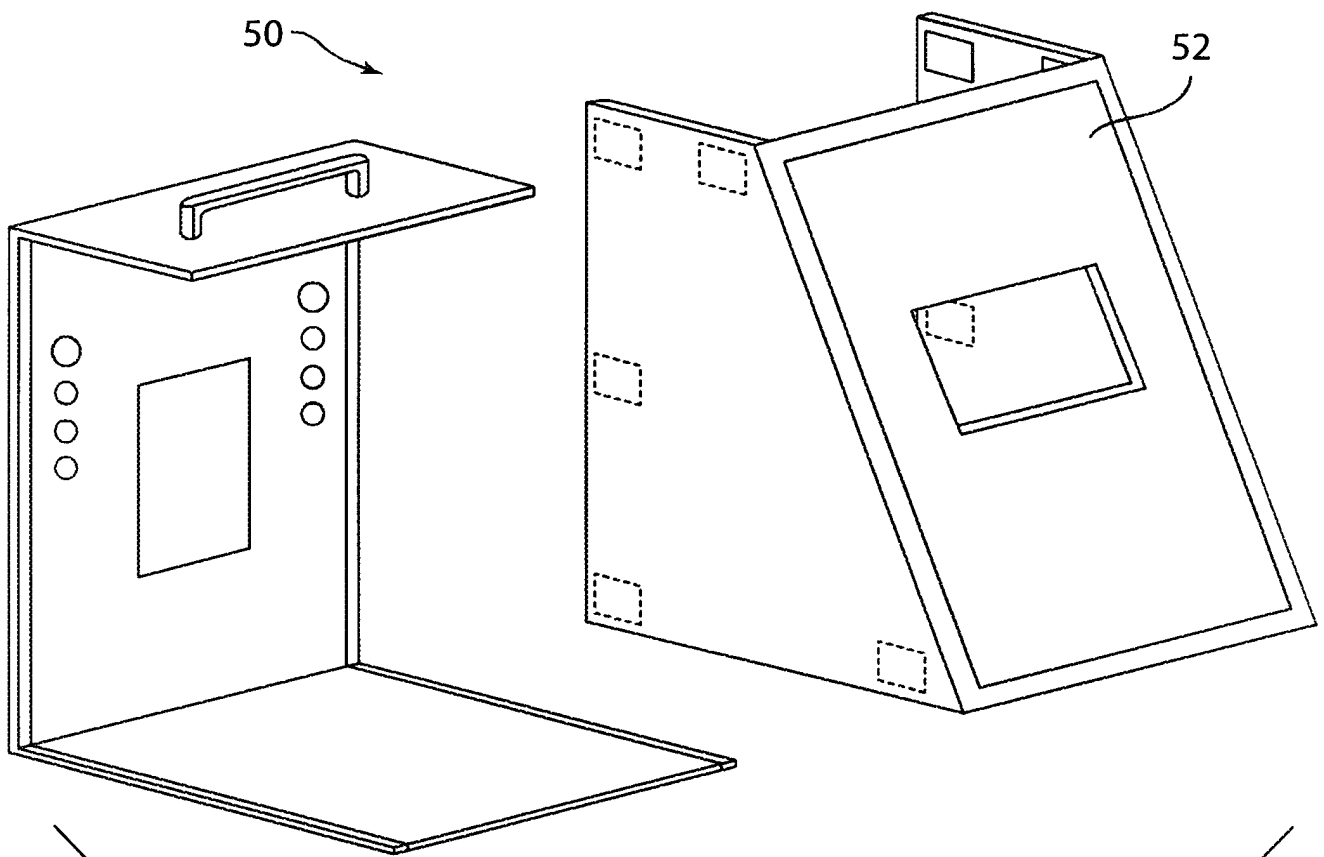

FIG. 2

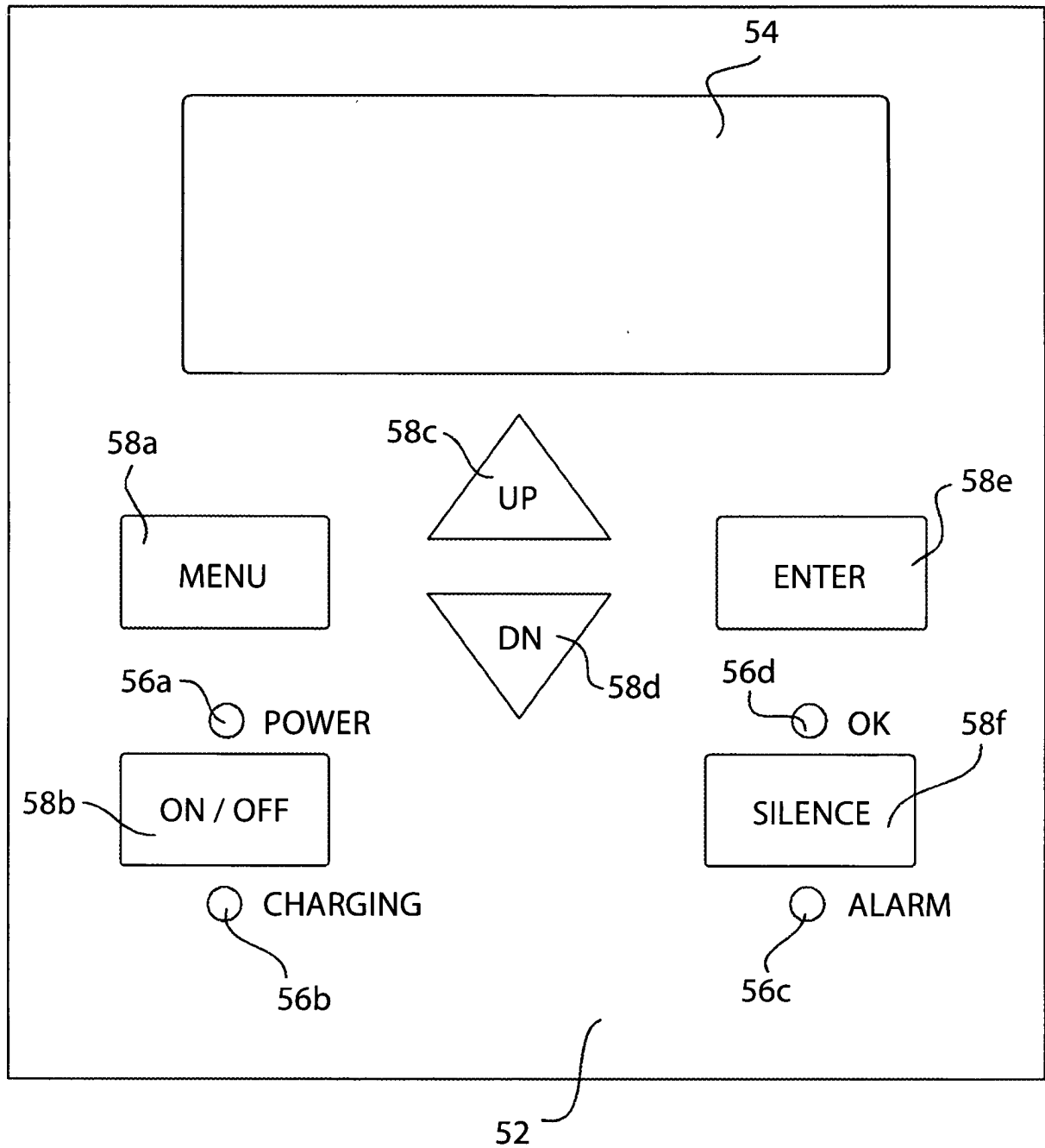

FIG. 3

FIG. 4



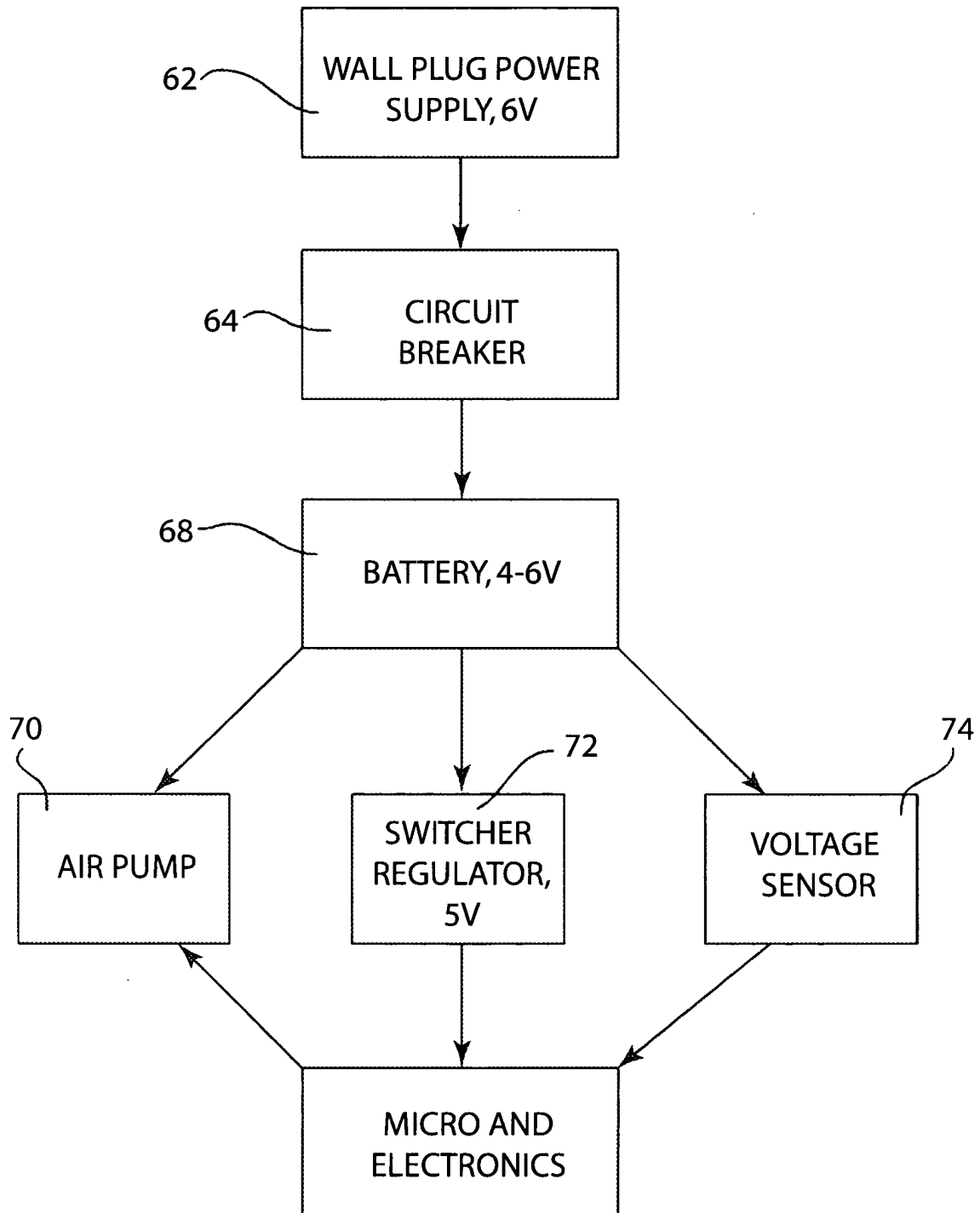

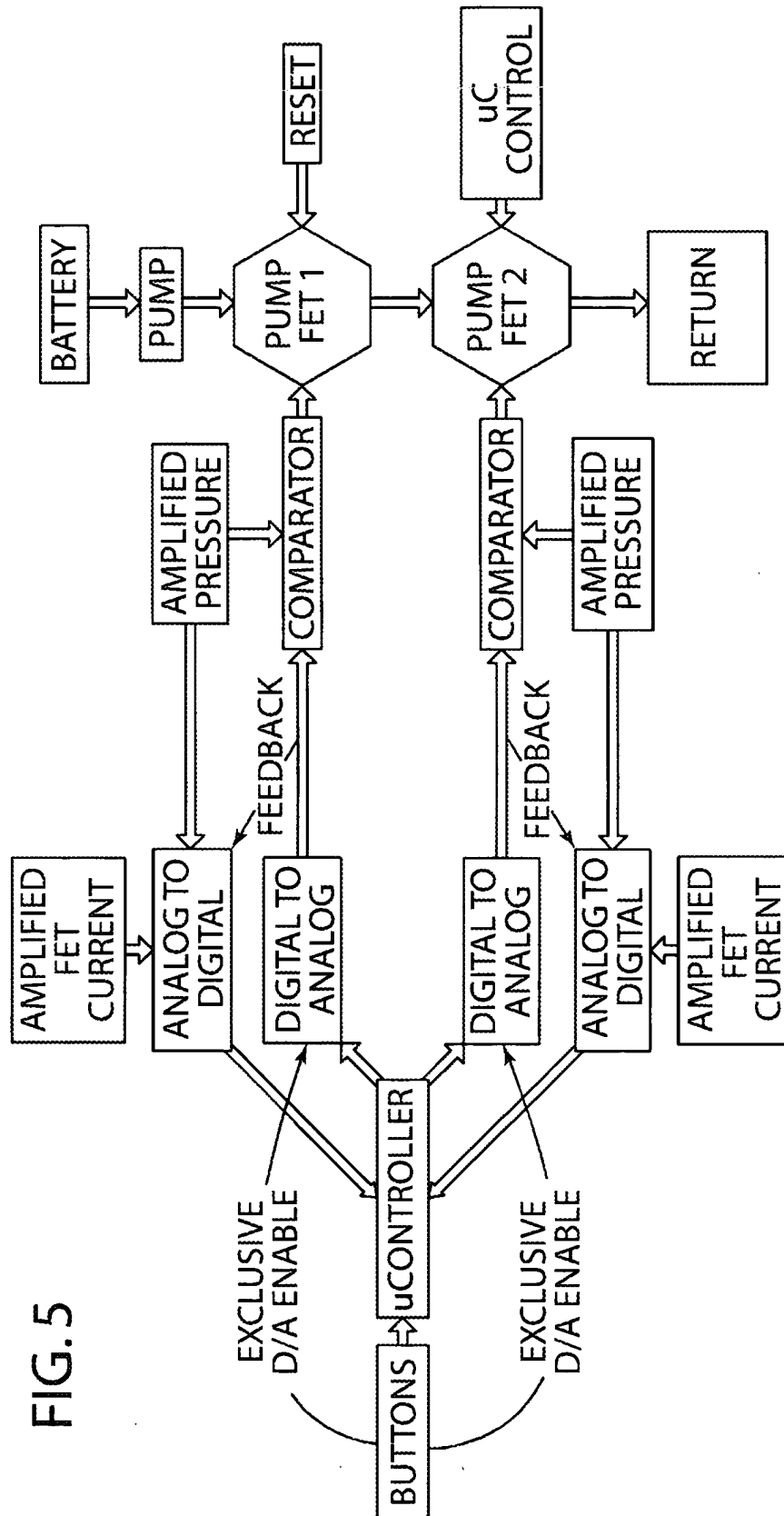

FIG. 6

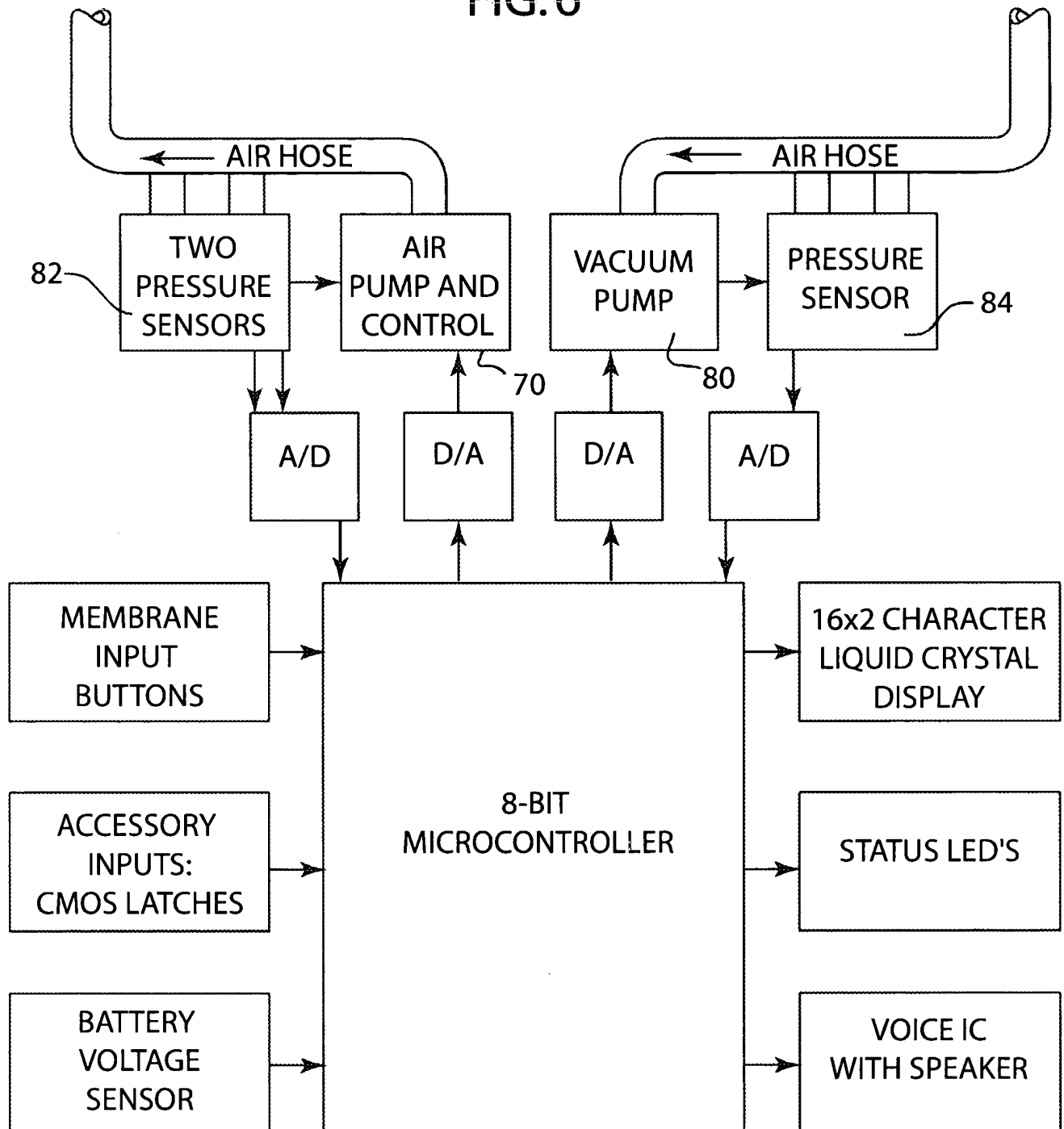

FIG. 7

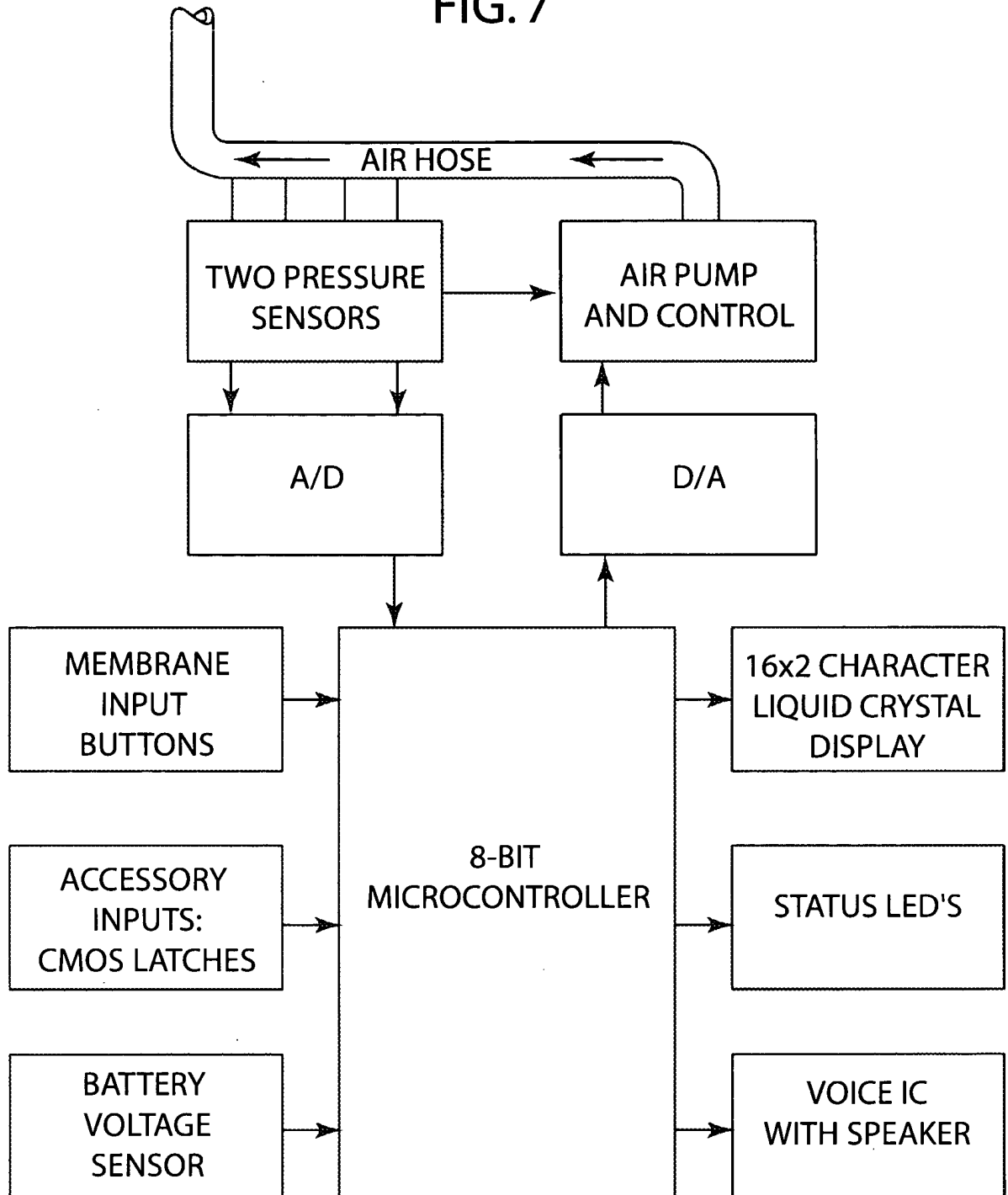

FIG. 8

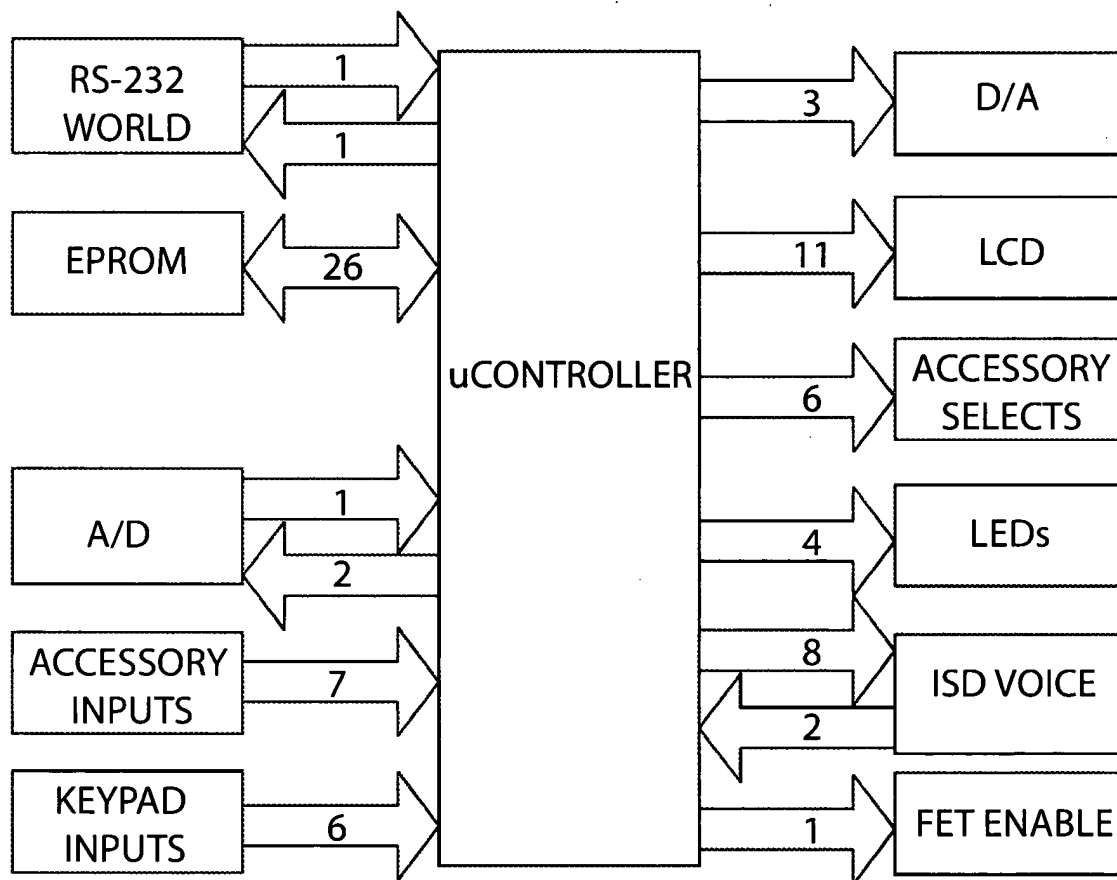

FIG. 9





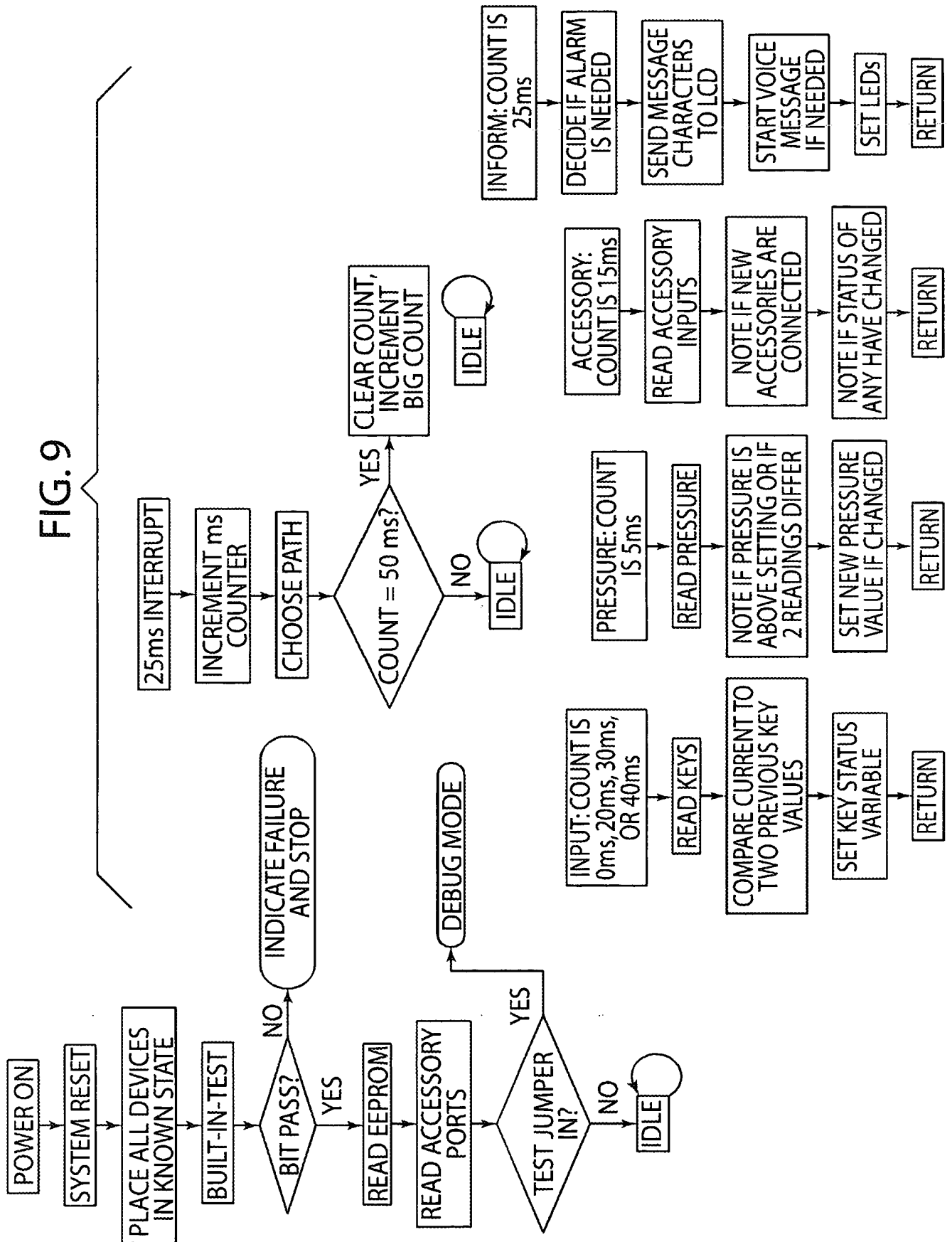

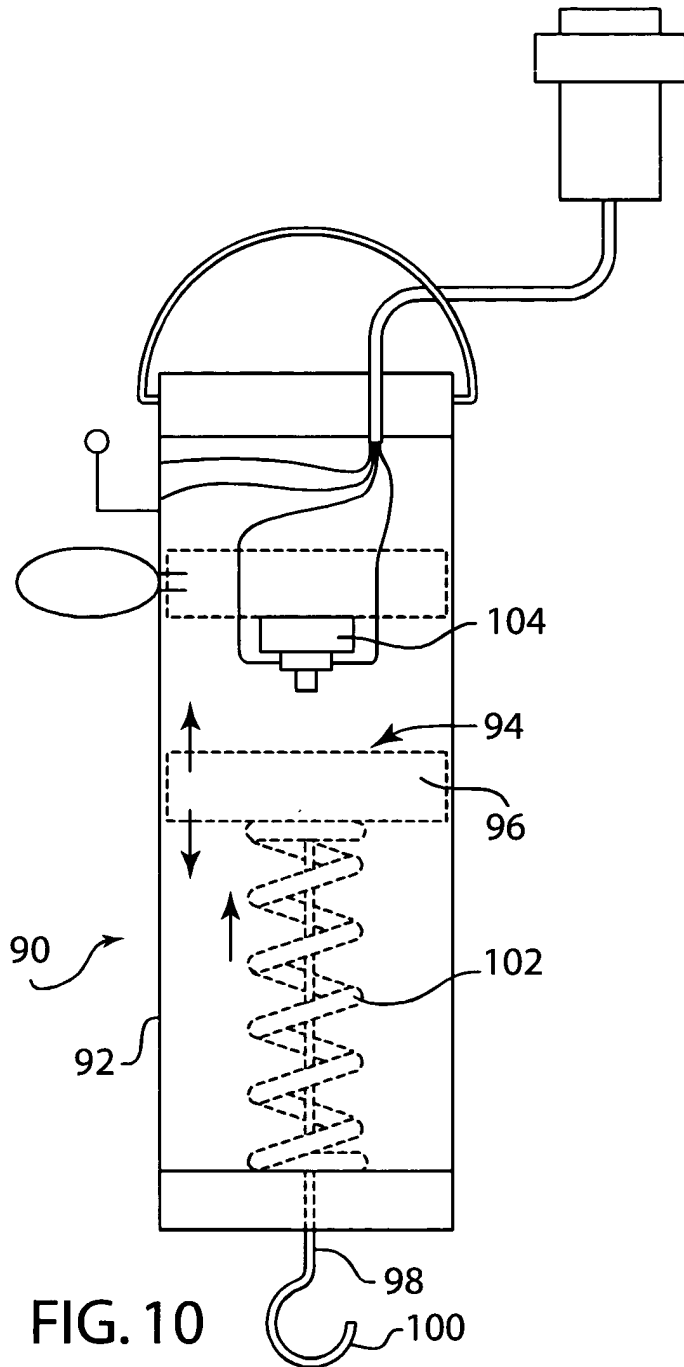

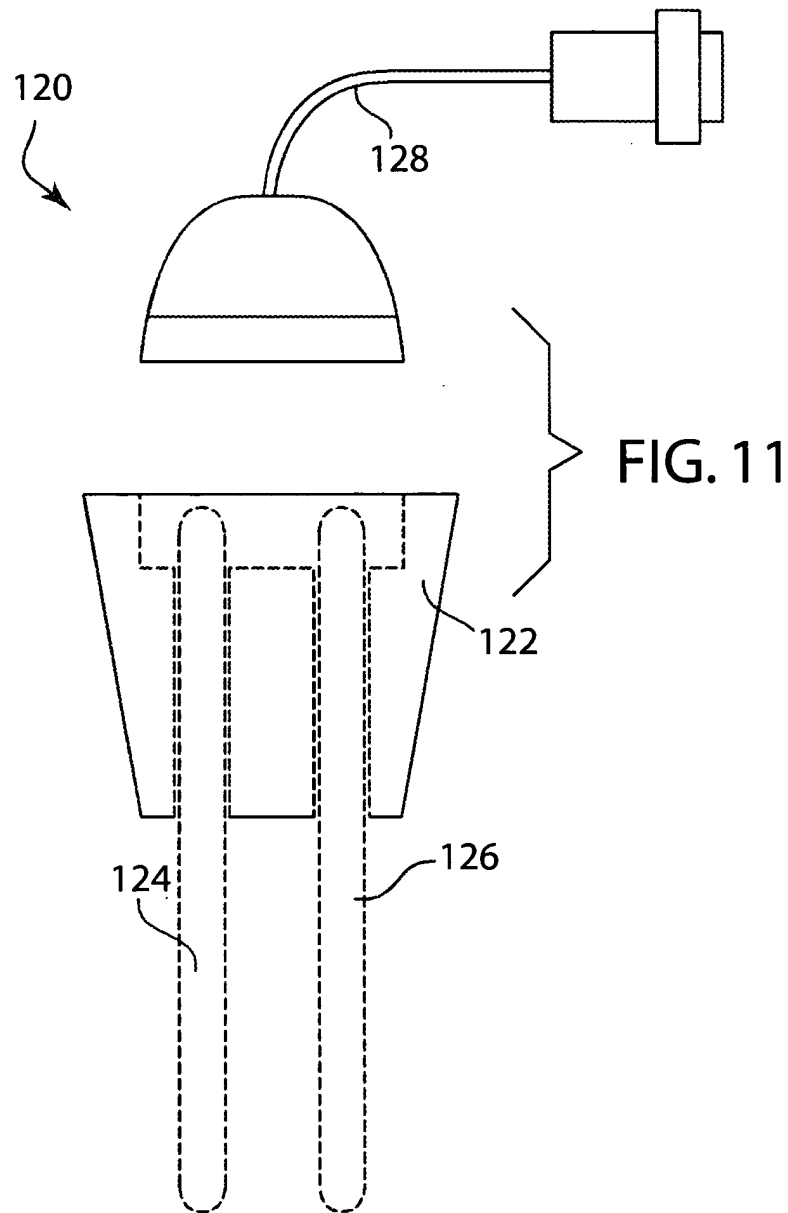

FIG. 12

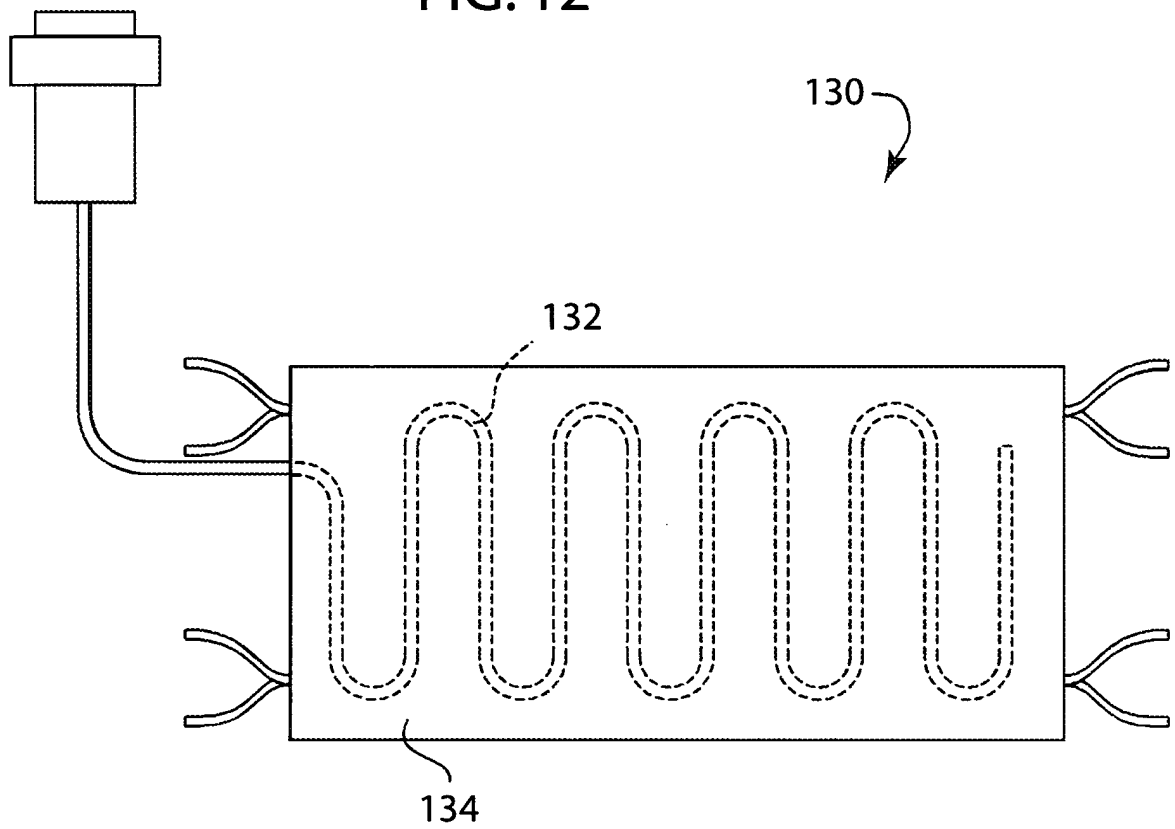

FIG. 13



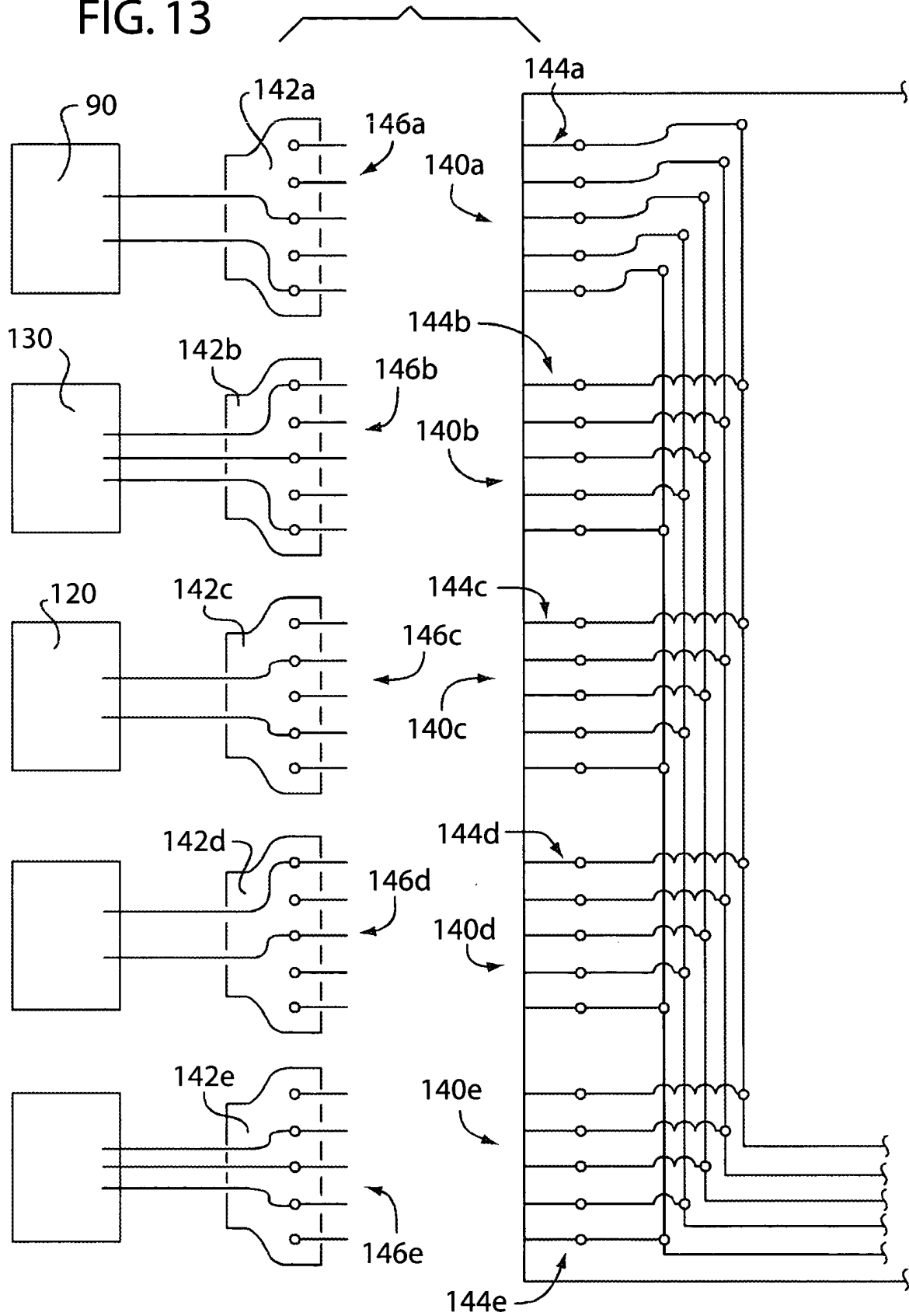

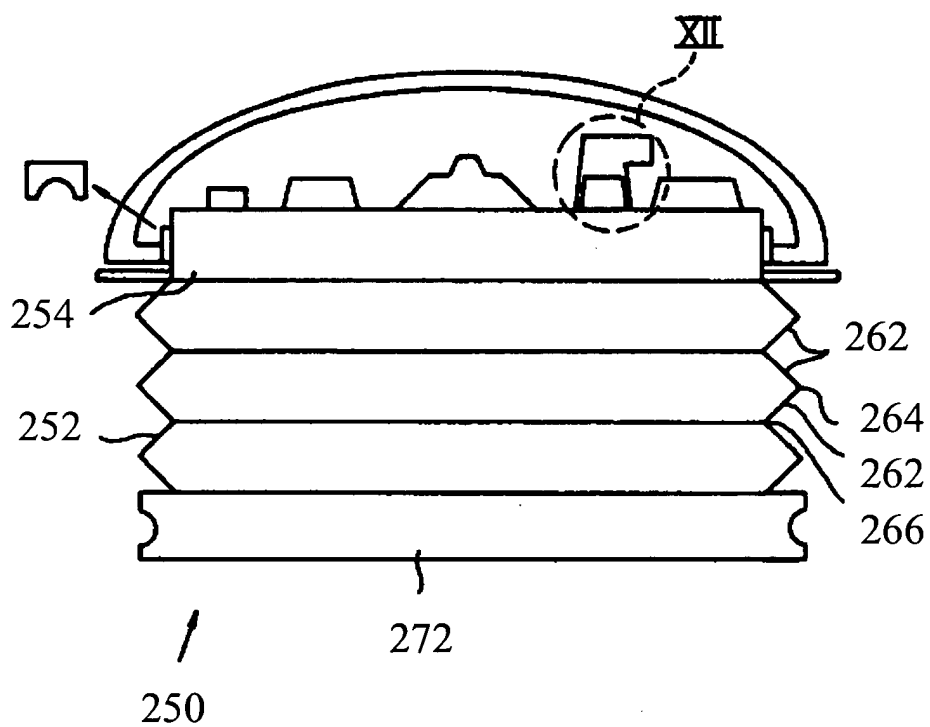

FIG. 14

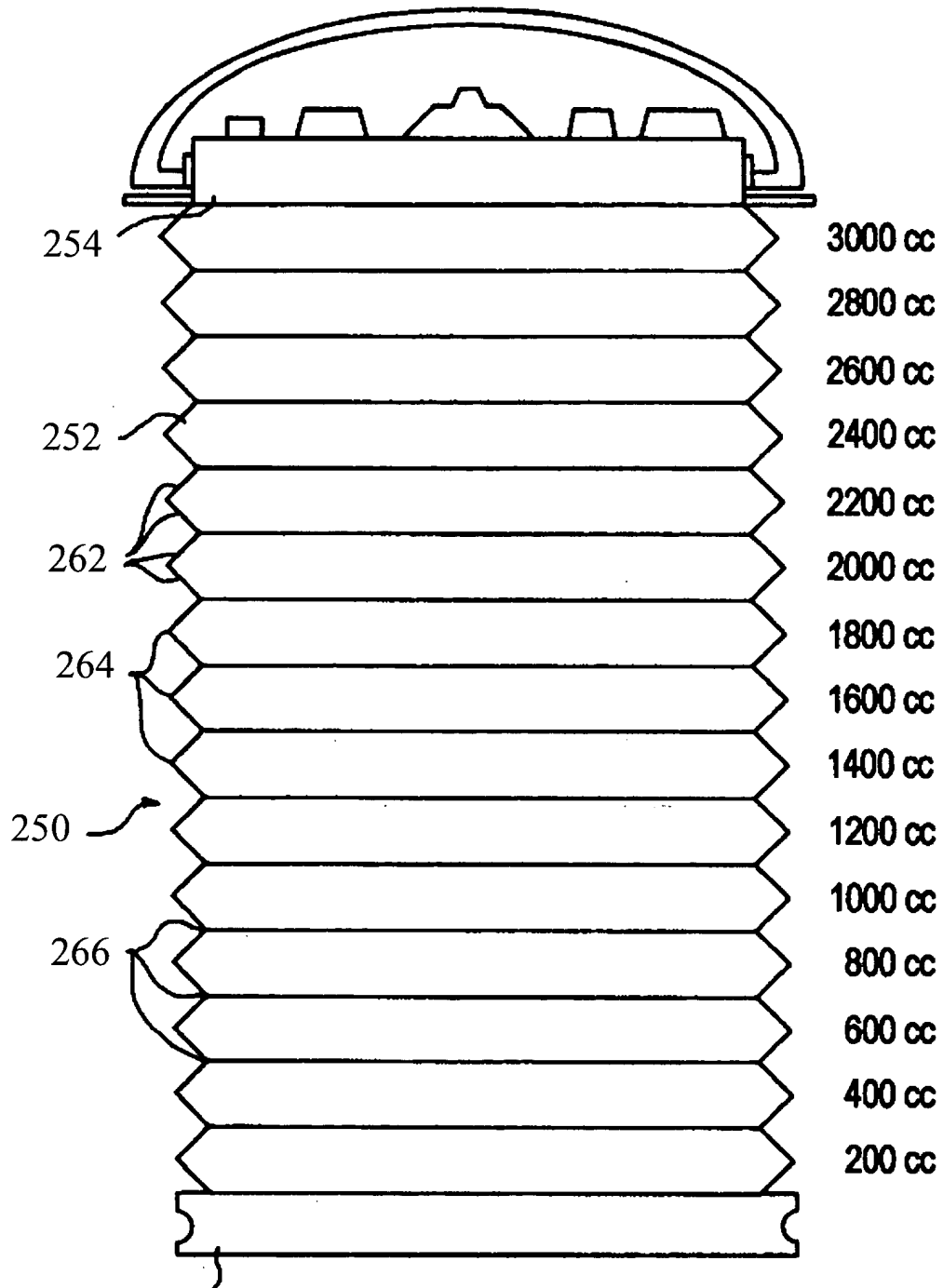

FIG. 15

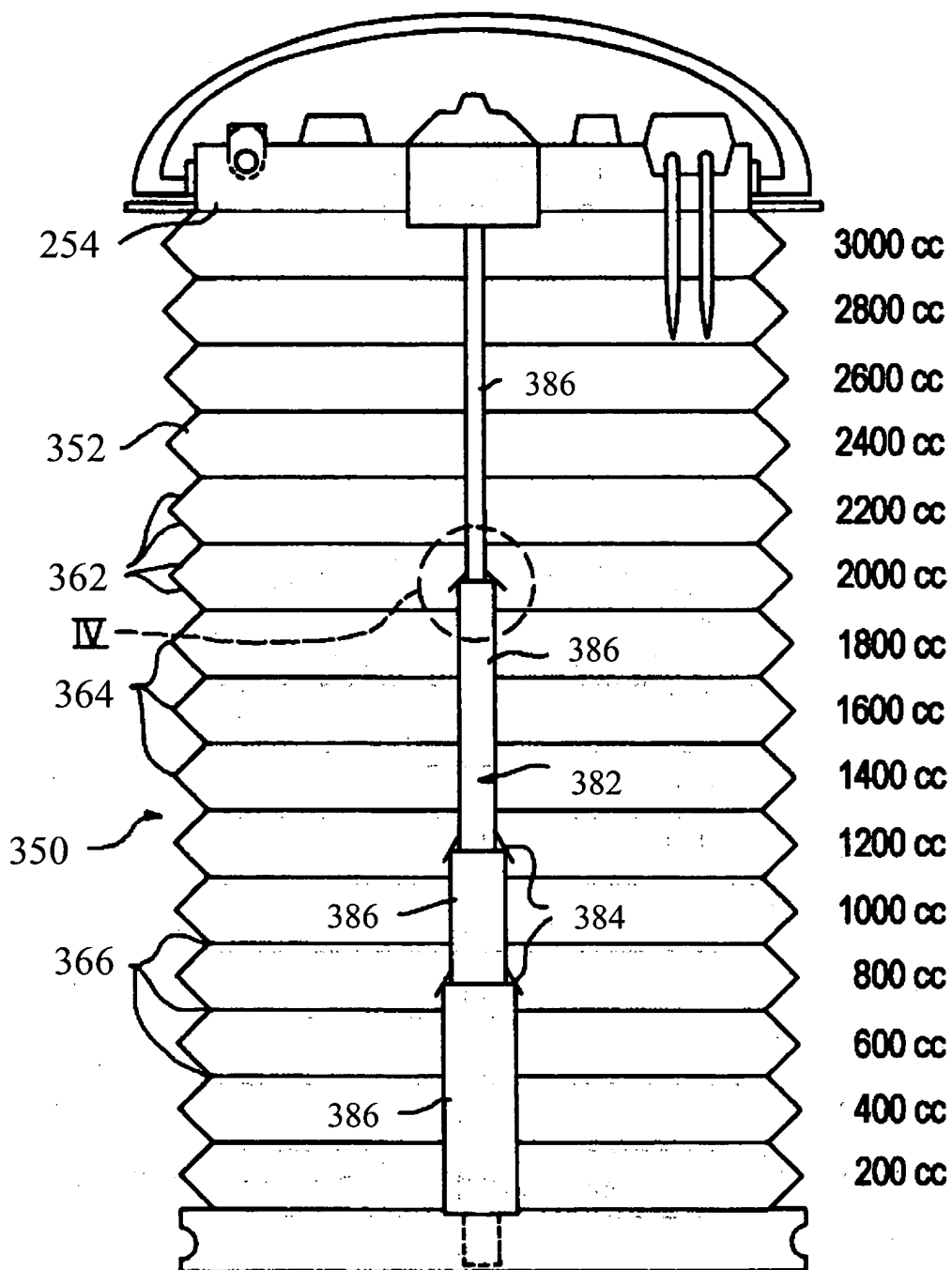

FIG. 16

PATIENT MONITOR

LELAND L. LADD

LADD MNTR02

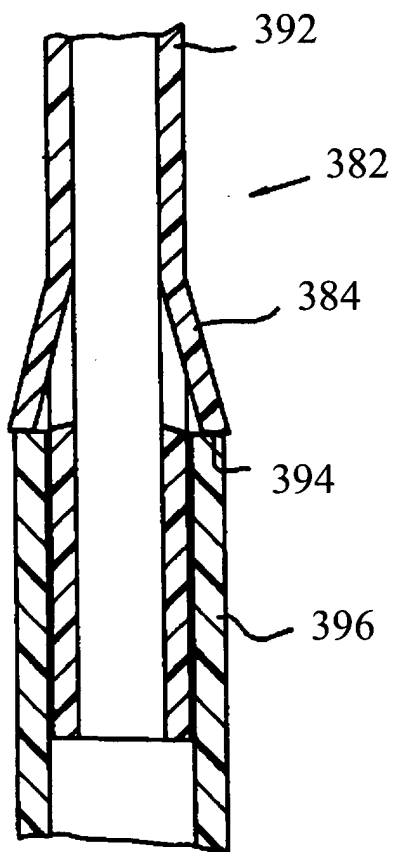

FIG. 17

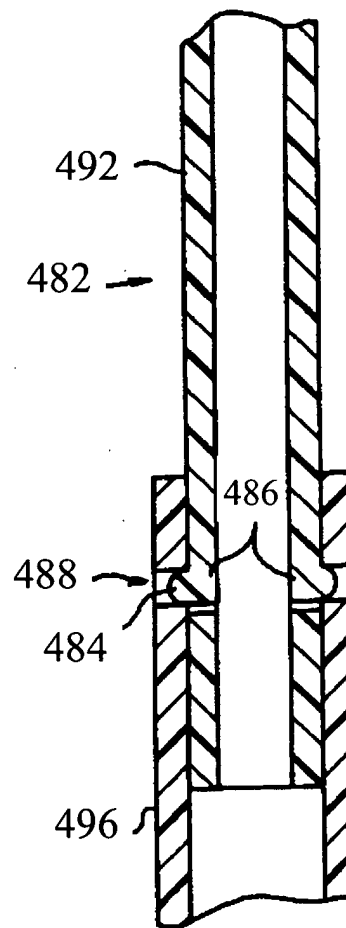

FIG. 18

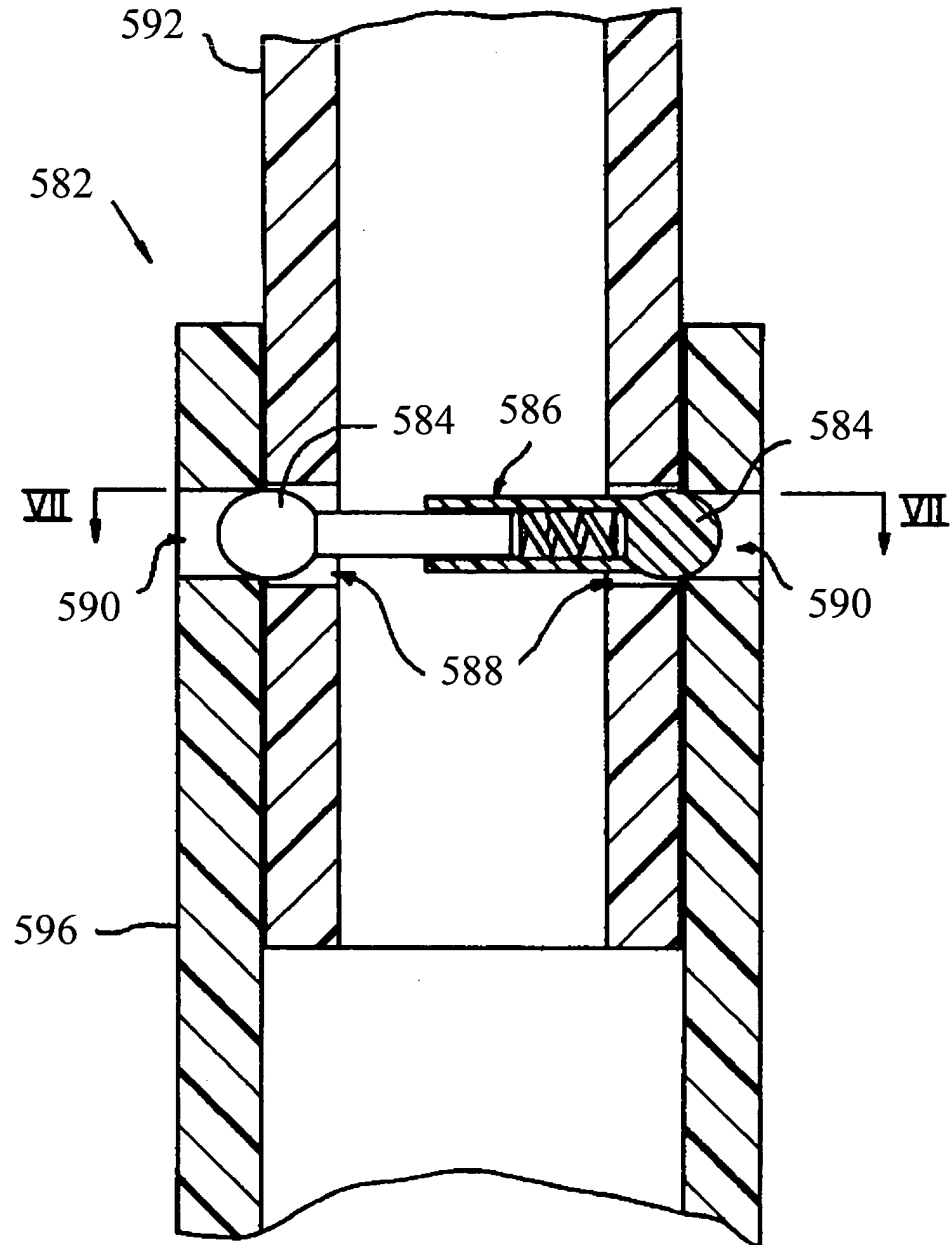

FIG. 19

PATIENT MONITOR
LELAND L. LADD
LADD MNTR02

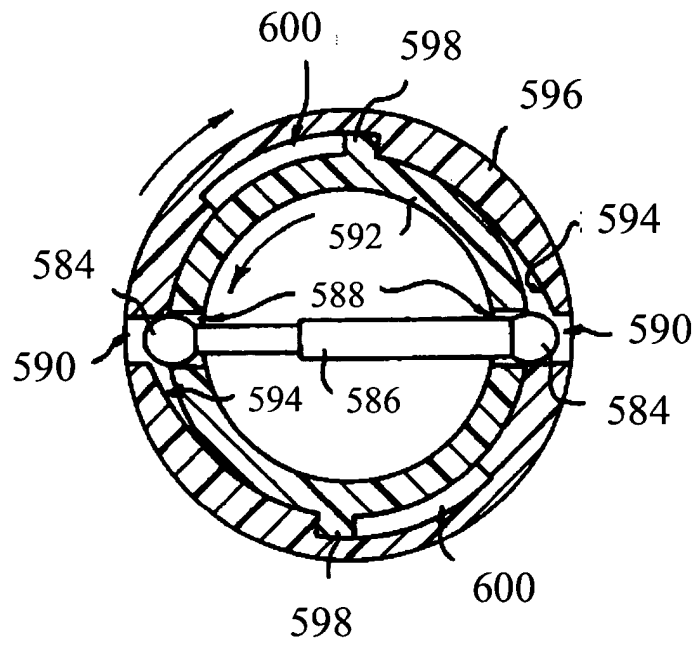

FIG. 20

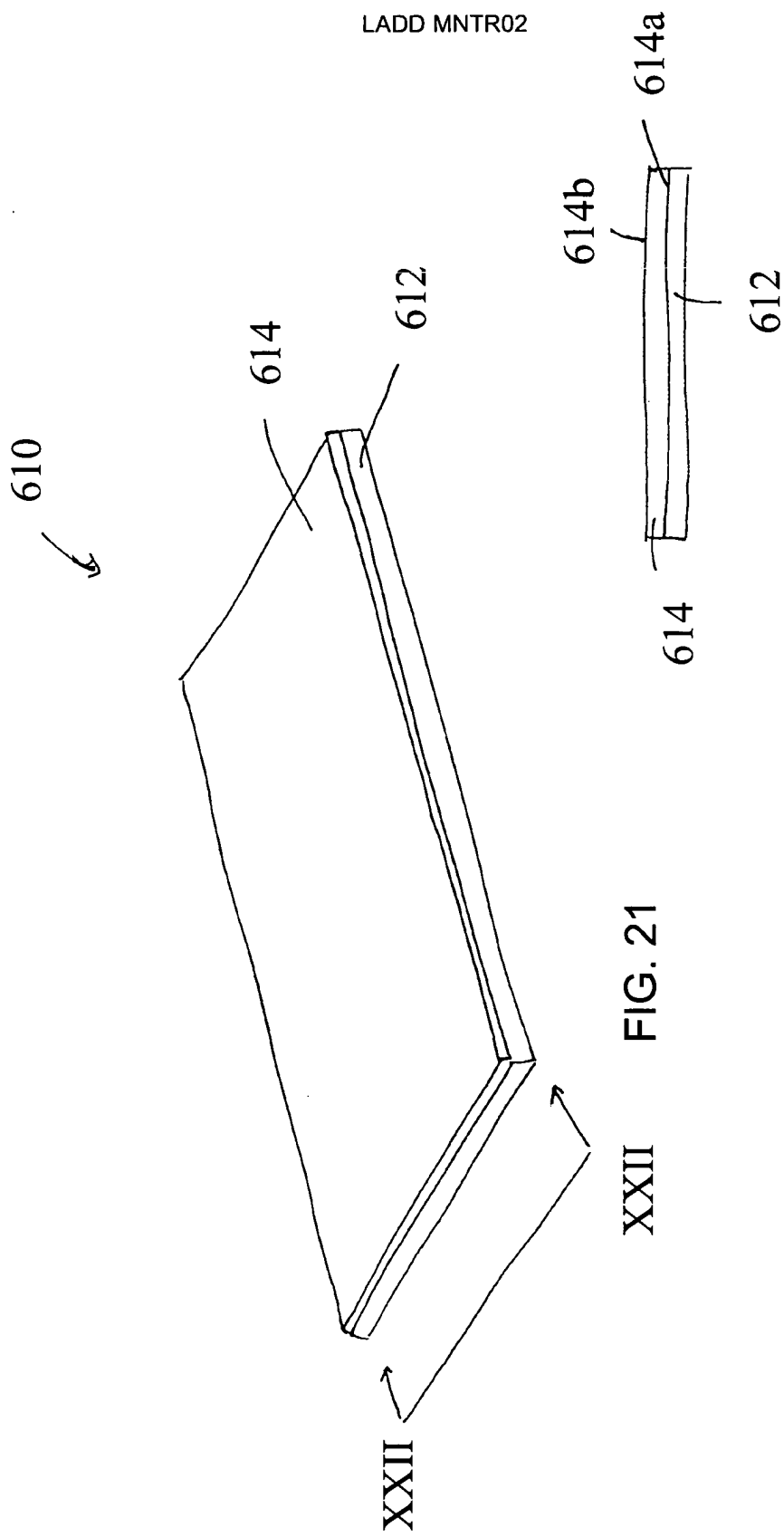

FIG. 22

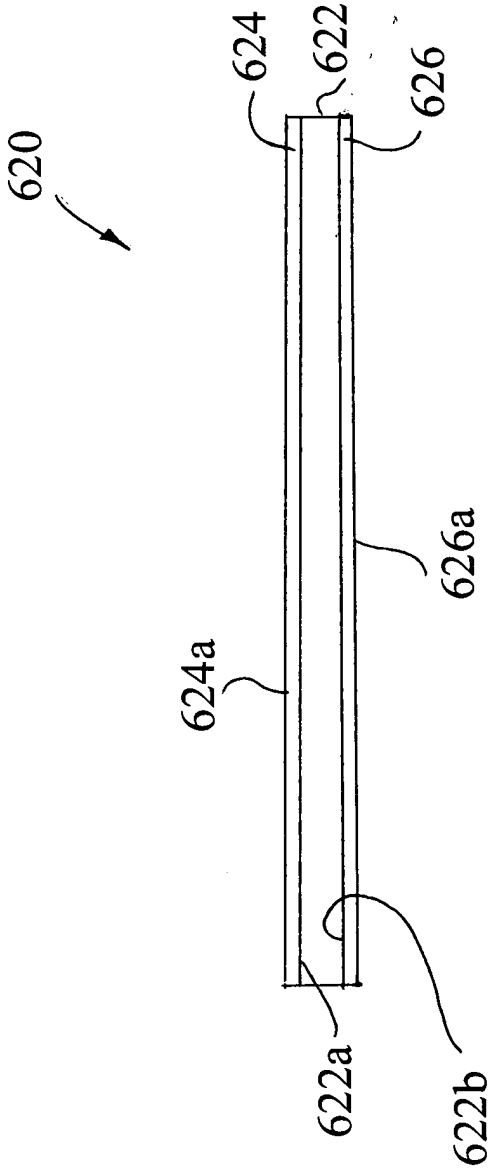

FIG. 23

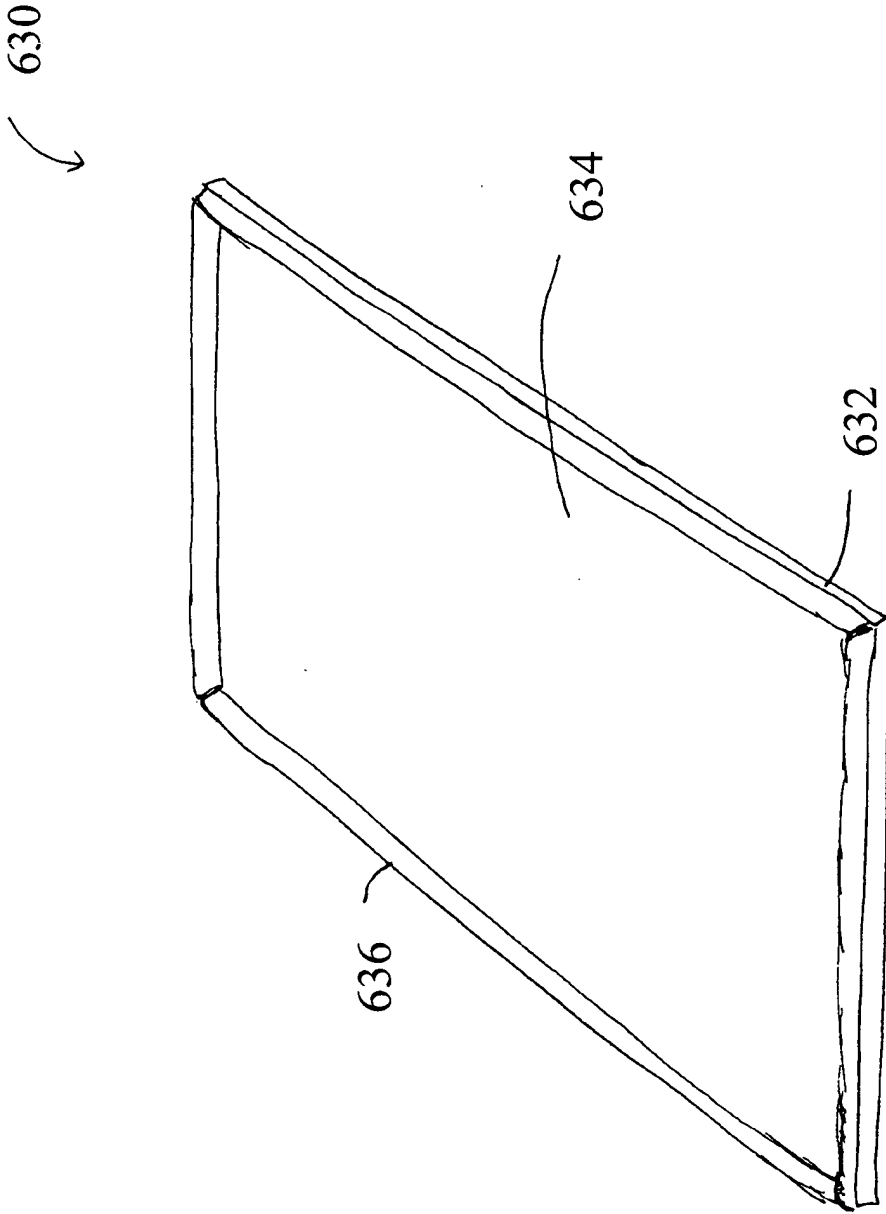

FIG. 24



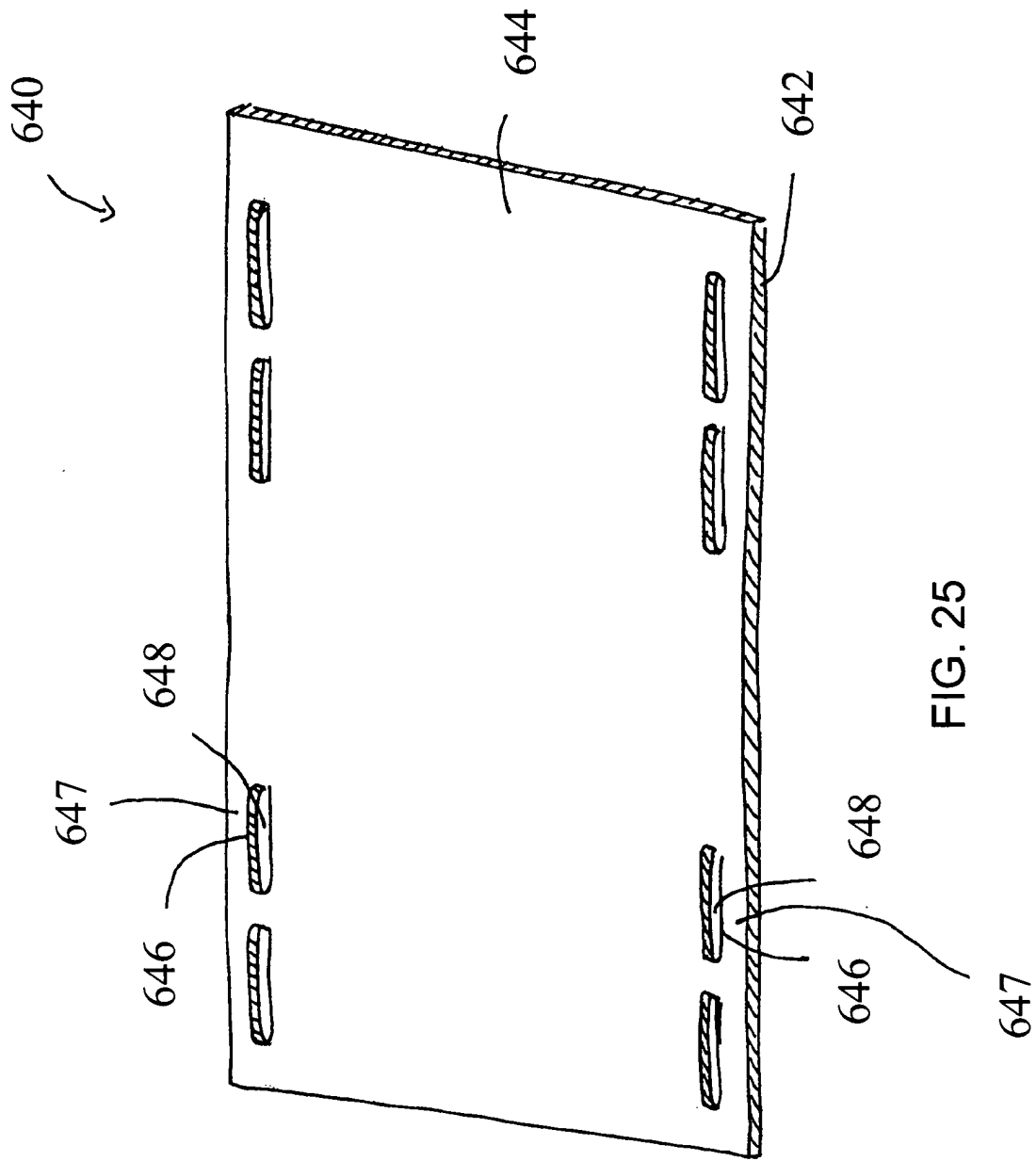

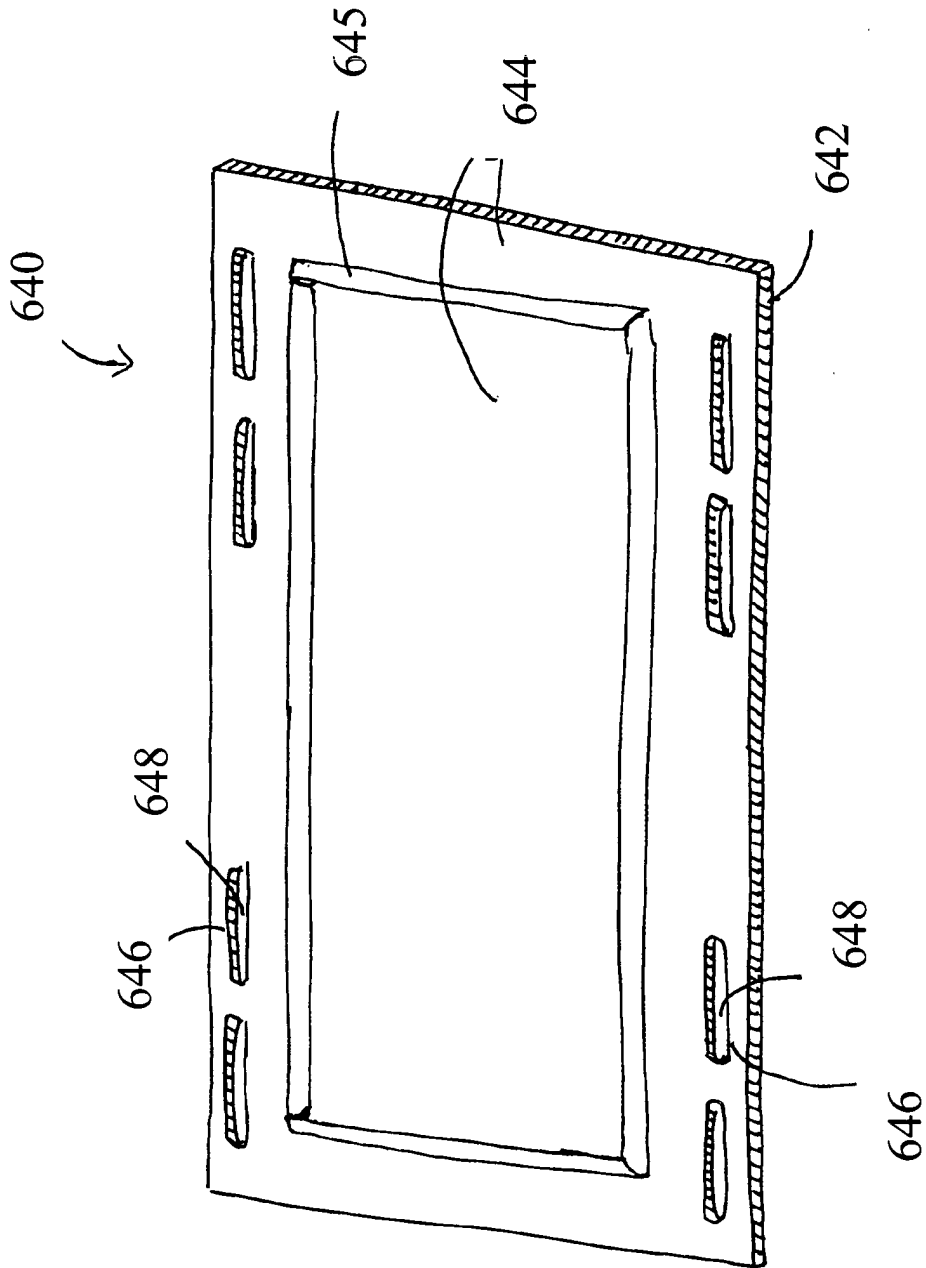

FIG. 26

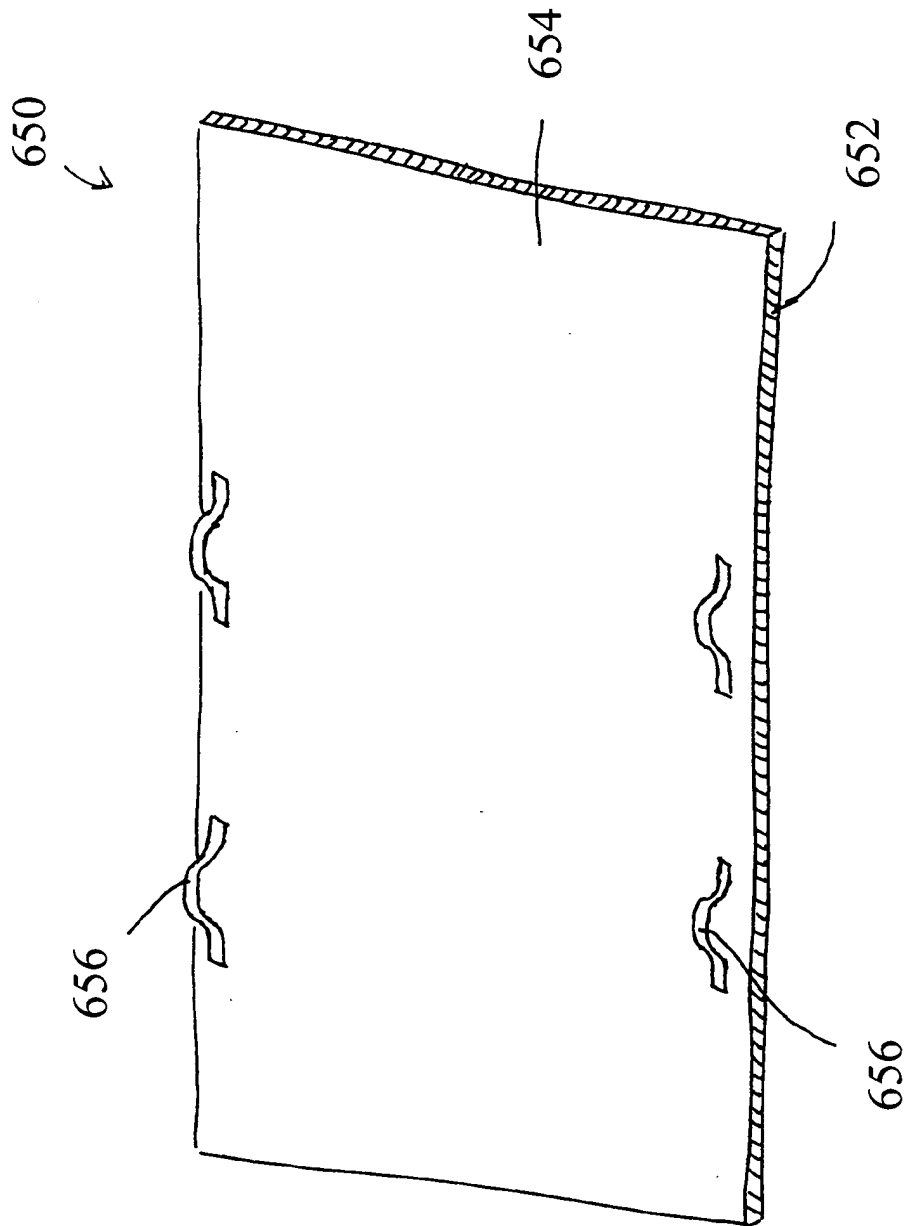

FIG. 27